SonoPath
Clinical Sonography & Telecytology
EDUCATIONAL TELECONSULTATION SERVICES™

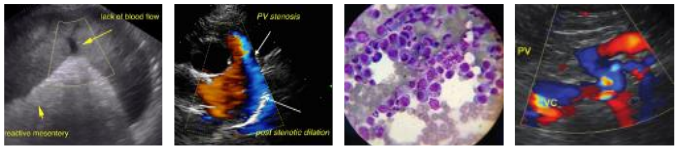

SonoPath.com
1-800-838-4268 info@sonopath.com

PATIENT
Maggie Mae Roscoe

SPECIES
Canine

BREED
Labrador Retriever

SEX
Female

AGE
3 months

WEIGHT
21lbs

INTERPRETED BY
Maggie Machen Lamy, DVM, DACVIM (Cardiology)

IMAGING PERFORMED BY
Jacquie Pankatz, DVM

HOSPITAL NAME
Mountain Vista Veterinary Hospital

REFERRING VET
Dr. Pankatz

INVOICE
27644

DATE
11/24/22

PRESENTING CLINICAL SIGNS

History: Maggie Mae presented for her second puppy booster on October 14th 2022. She was noted to have a grade 1 heart murmur. At that time I suspected it to be an innocent puppy murmur. She presented on November 3rd with an acute onset of severe vomiting and drooling, at that time her heart murmur had progressed grade 3 right sided PMI. Maggie Mae had ingested what appeared to be ++ dirt radiographically and had GI distension. She was treated with supportive care and made a full recovery. November 11th she came in for a booster. Her heart murmur remained at a grade 3 PMI right side. A cardiac u/s was recommended. Maggie Mae is asymptomatic and appears to be a normal growing puppy. Please advise on prognosis, when to follow-up and risk of anesthesia as owner is wishing to spay at 6 months.

ECHOCARDIOGRAM FINDINGS

2D, m-mode, color flow and doppler imaging is available. Normal mitral valve with no obvious prolapse into the left atrial lumen. No mitral regurgitation with normal left atrial dimension. Normal LV diameter with adequate myocardial function. Normal LV wall thickness. The tricuspid valve appears normal in form and function. No TR. Normal right atrial and ventricular diameter and morphology indicating no overt evidence of pulmonary arterial hypertension. The pulmonic and aortic valves are normal in morphology and mobility. No aortic and mild pulmonic insufficiency. A perimembranous VSD is readily visualized; L-R just below the aortic valve. Normal aortic and pulmonic outflow velocity. No pericardial or pleural effusion noted. No obvious cardiac tumors.

CARDIAC CHART

CANINE CARDIAC PARAMETERS	MR VMAX (m/s)	TR VMAX (m/s)	LA/AO (Boon method)	LA/AO (Heart Base; Swe)	FS (%)	EF (%)	EPSS (cm)
NORMAL PARAMETER	4.5-5.5	<2.7	1.3	<1.6	28-40	40-100	<0.6
PATIENT	NA	NA	1.1	1.4	37	68	NM
CANINE CARDIAC PARAMETERS	**HR** (BPM)	**AV VMAX** (m/s)	**PV MAX** (m/s)	**BODY WEIGHT** (kg)	**LA** 2D short axis Base view (cm)	**LVIDd** Avg; 2D and m-mode short axis (cm)	**LVIDs** Avg; 2D and m-mode short axis (cm)
NORMAL PARAMETER	50-100	0.7-1.7	0.7-1.6	BELOW	BELOW	BELOW	BELOW
PATIENT	NM	1.5	1.4	2.6	2.4	3.5	2.2
*Normal chamber parameters expressed as a mean value (SD)				3	1.27 (5.3)	2.46 (2.46)	1.36 (5.5)
BODY WEIGHT DEPENDENT PARAMETERS				5	1.40 (4.5)	2.74 (5.2)	1.60 (4.7)
**Note: All measurements based upon multi-modal images and methods. An average value is reported.*				10	1.50 (3.8)	3.27 (3.5)	2.06 (3.1)
				15	1.83 (2.0)	3.71 (2.4)	2.43 (2.1)
				20	2.02 (1.9)	4.14 (2.2)	2.80 (2.0)
				25	2.18 (2.4)	4.48 (2.9)	3.10 (2.5)
				30	2.33 (3.3)	4.83 (3.9)	3.39 (3.4)
				35	2.48 (4.3)	5.17 (5.0)	3.69 (4.5)
				40	2.62 (5.2)	5.48 (6.1)	3.96 (5.4)
				50	2.88 (7.1)	6.07 (8.3)	4.46 (7.4)

Adapted from June Boon, Veterinary Echocardiography, 1998
Rishniw M and Hollis NE, J Vet Intern Med 2000; 14:429-435
Hansson et al, Vet Rad and Ultrasound 2002
Bonagura et al. Echocardiography: principles of interpretation, Vet Clin North Am 15:1177, 1995

INTERPRETATION OF THE FINDINGS & FURTHER RECOMMENDATIONS

SonoPath
Clinical Sonography & Telecytology
EDUCATIONAL TELECONSULTATION SERVICES™

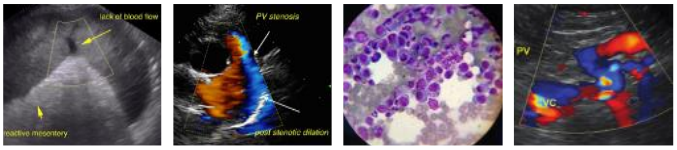

SonoPath.com
1-800-838-4268 info@sonopath.com

PATIENT
Maggie Mae Roscoe

SPECIES
Canine

BREED
Labrador Retriever

SEX
Female

AGE
3 months

WEIGHT
21lbs

INTERPRETED BY
Maggie Machen Lamy, DVM, DACVIM (Cardiology)

IMAGING PERFORMED BY
Jacquie Pankatz, DVM

HOSPITAL NAME
Mountain Vista Veterinary Hospital

REFERRING VET
Dr. Pankatz

INVOICE
27644

DATE
11/24/22

The cause of the murmur is a perimembranous ventricular septal defect (VSD). The shunt is allowing left to right high velocity flow, with no evidence of significant volume overload of the left heart at this time. The size of the defect is relatively small, and typically small shunts do not significantly impact patient QOL or lifespan. Monitoring is advised for any progressive cardiac dilation or dysfunction lifelong. No concurrent issues such as systolic dysfunction or pulmonary hypertension are noted in this study. The LA and LV both measure normal for this body size, indicating low current risk for complication. No additional congenital defects are observed.

No cardiac medications are clearly indicated. Assessment for progressive LA or LV dilation in the future will help predict long term prognosis, which is fair at this time. Omega fatty acid supplementation and mild salt restriction may be of some long-term benefit. Monitor for development of a cough, labored breathing, exercise intolerance or collapse episodes.

Anesthetic risk is considered mild if needed. Cardiac protective drug choices (opioid/benzodiazepine premedication, propofol or alfaxalone induction, isoflurane gas) are recommended. Pre-oxygenate for 5-10 minutes prior to induction. Monitor for arrhythmias, hypotension, and hypoxia both intra and post-operatively and intervene as necessary. Mild IV fluid restriction is recommended to avoid fluid overload. Avoid heart rate stimulating drugs such as atropine unless clinically indicated.

Recommend conservative monitoring with a recheck echocardiogram in 12 months to assess for progression. sooner if any development of clinical signs.

IMAGES

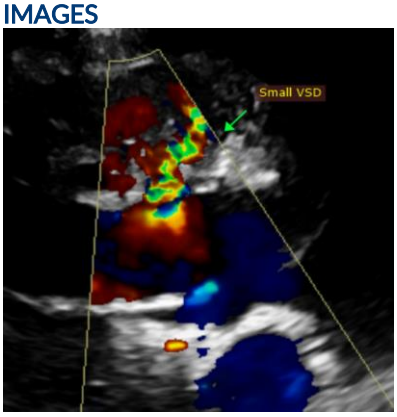

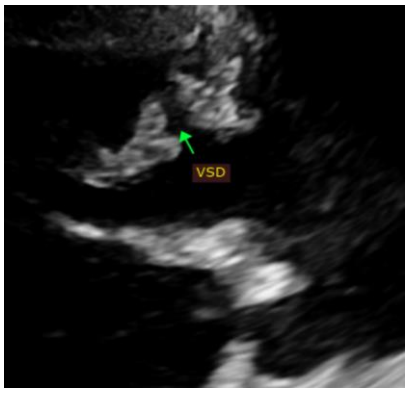

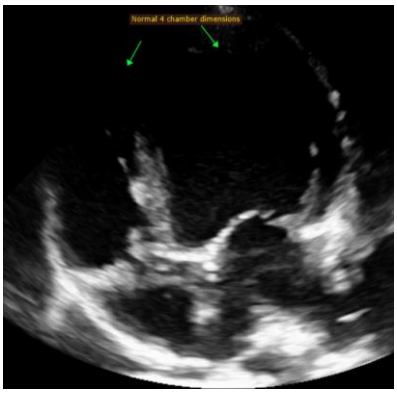

The information and recommendations provided are based on the images presented by the referring veterinarian. No evaluation can be communicated regarding pathology that was not visible in the image/video clips provided.

Thank you for this referral. This report was generated using transcription software, and minor dictation errors may be present. If the clinical or image interpretation does not parallel your findings or if I can be of any further assistance, please contact me.

Maggie Machen Lamy, DVM
Diplomate of the American College of Veterinary Internal Medicine (Cardiology)
info@sonopath.com

SonoPath
Clinical Sonography & Telecytology
EDUCATIONAL TELECONSULTATION SERVICES™

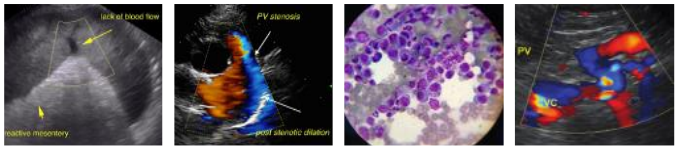

SonoPath.com
1-800-838-4268 info@sonopath.com

PATIENT
Maggie Mae Roscoe

SPECIES
Canine

BREED
Labrador Retriever

SEX
Female

AGE
3 months

WEIGHT
21lbs

INTERPRETED BY
Maggie Machen Lamy, DVM, DACVIM (Cardiology)

IMAGING PERFORMED BY
Jacquie Pankatz, DVM

HOSPITAL NAME
Mountain Vista Veterinary Hospital

REFERRING VET
Dr. Pankatz

INVOICE
27644

DATE
11/24/22